

症例の概要

主訴：唇が突出している

性別：女性

年齢：24歳9か月 (as of 20 Sep 2025)

検査日：2025.4.19

矯正治療開始日：2025.7.26

特記事項：CO $\approx$ CR

(ex. 歯ぎしり、食いしばり、顎関節症、顎偏位、補綴歯、欠損歯 etc.)

顔貌評価

年齢／性別

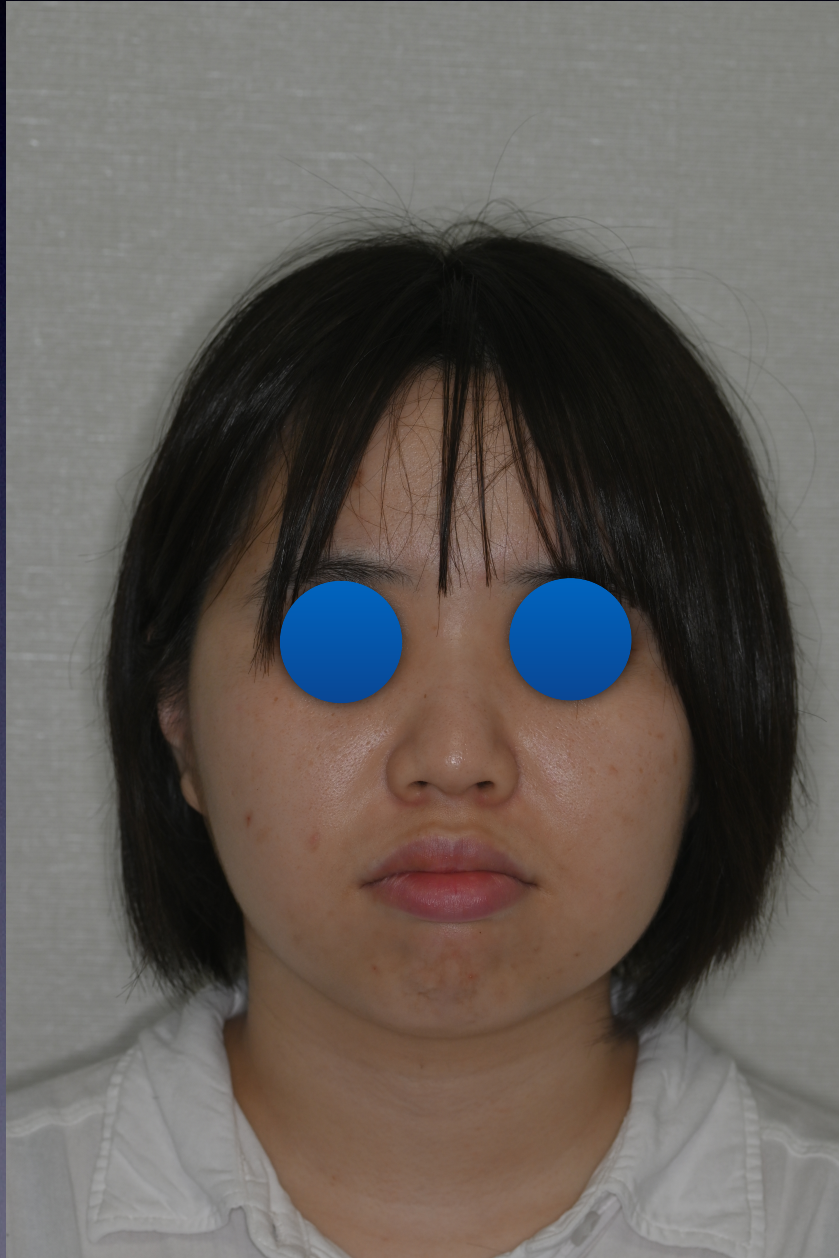

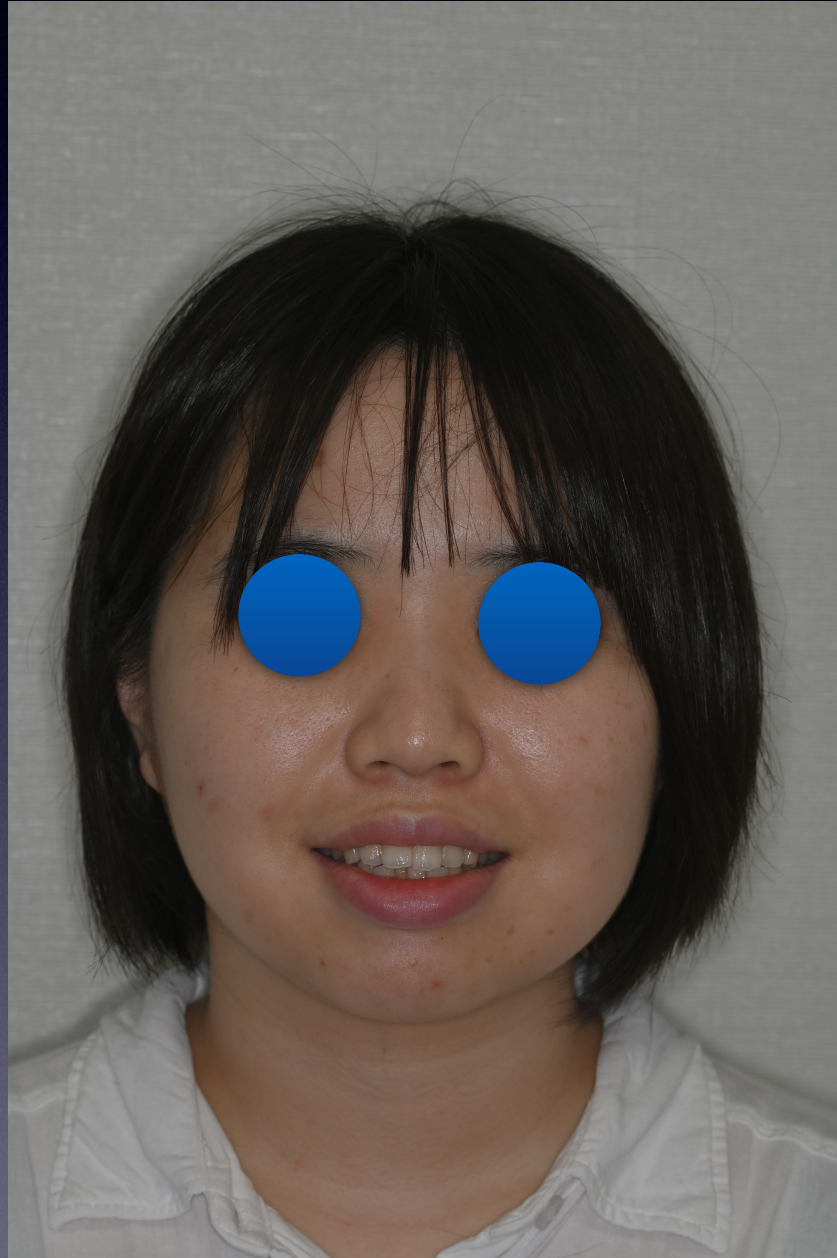

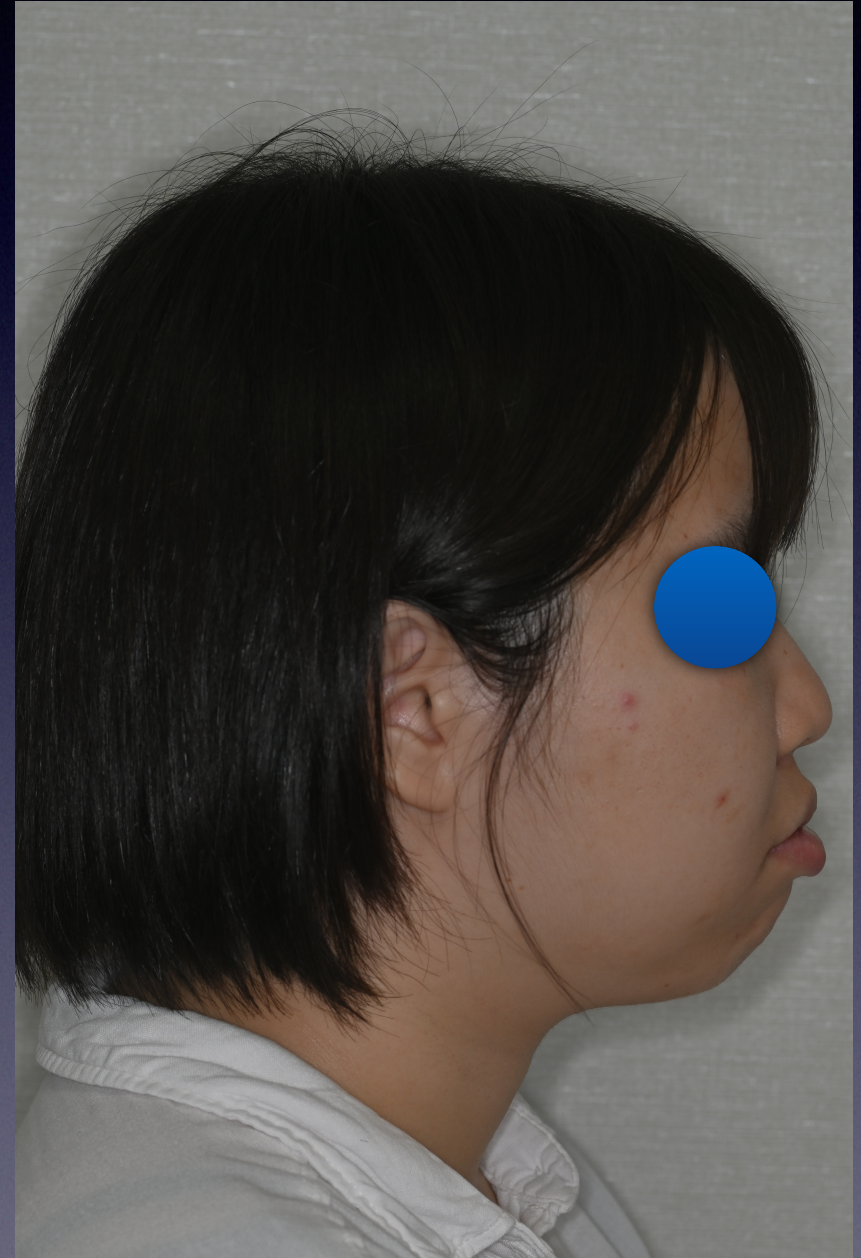

口腔内写真





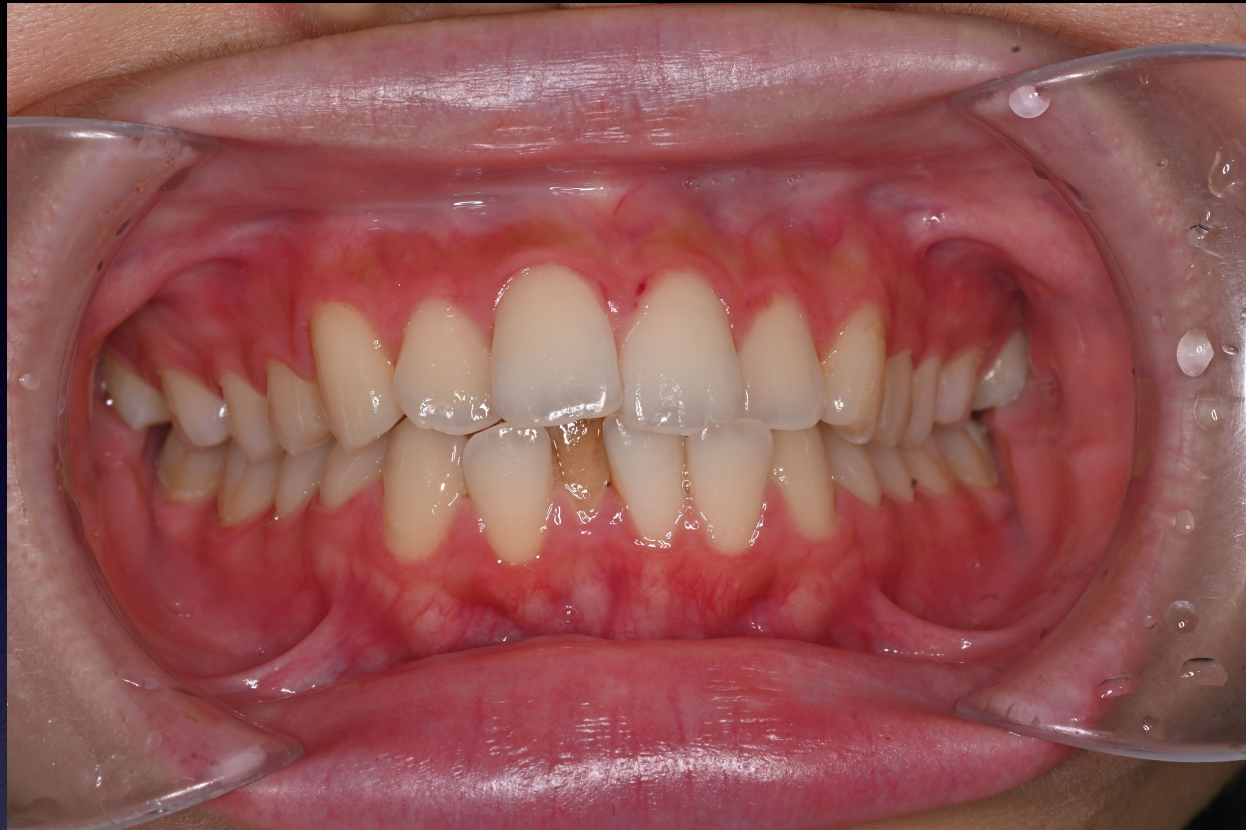

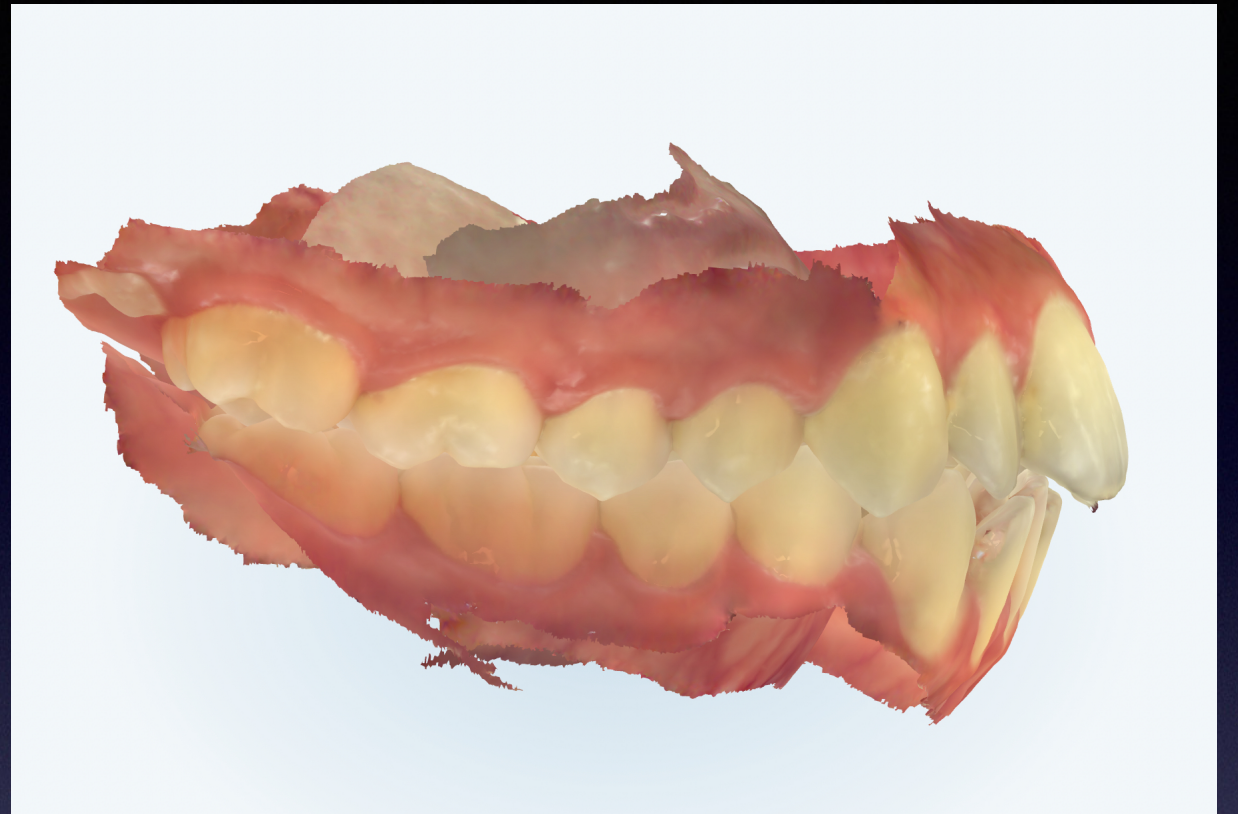

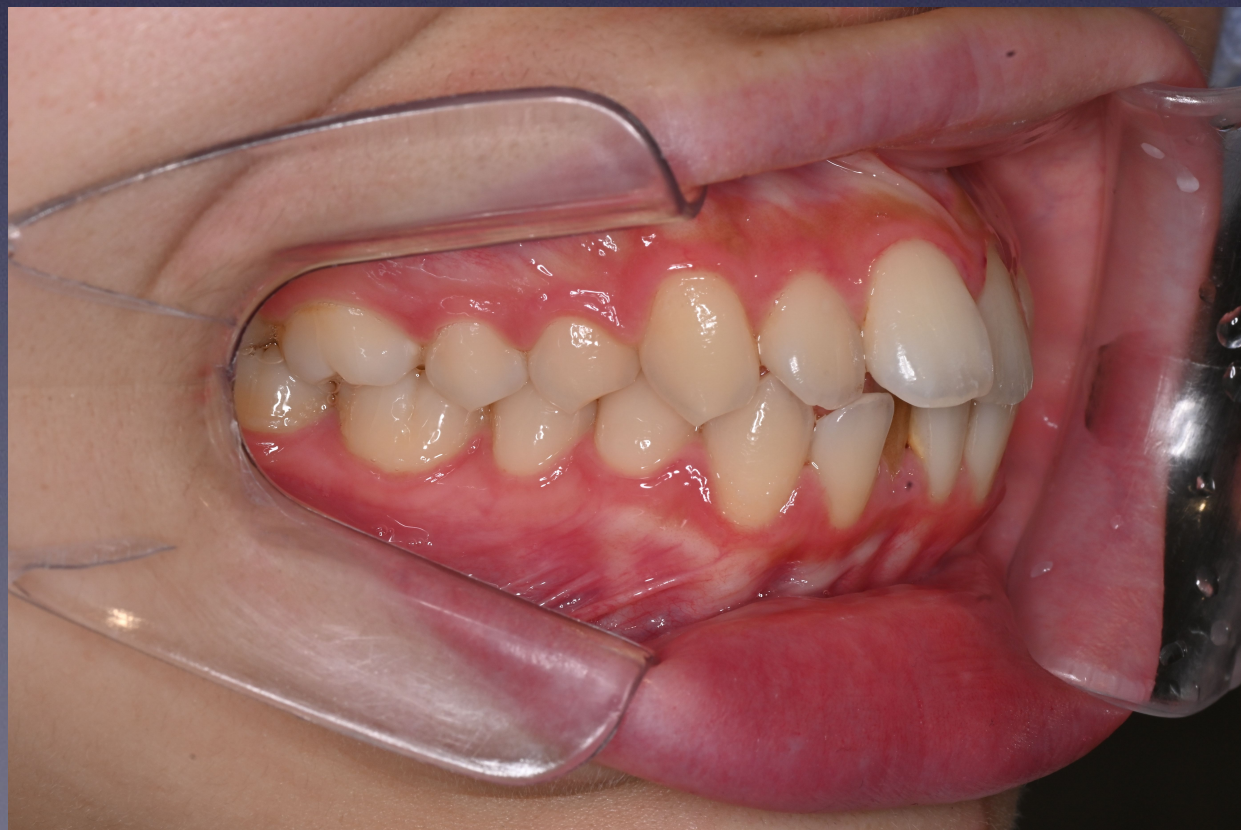

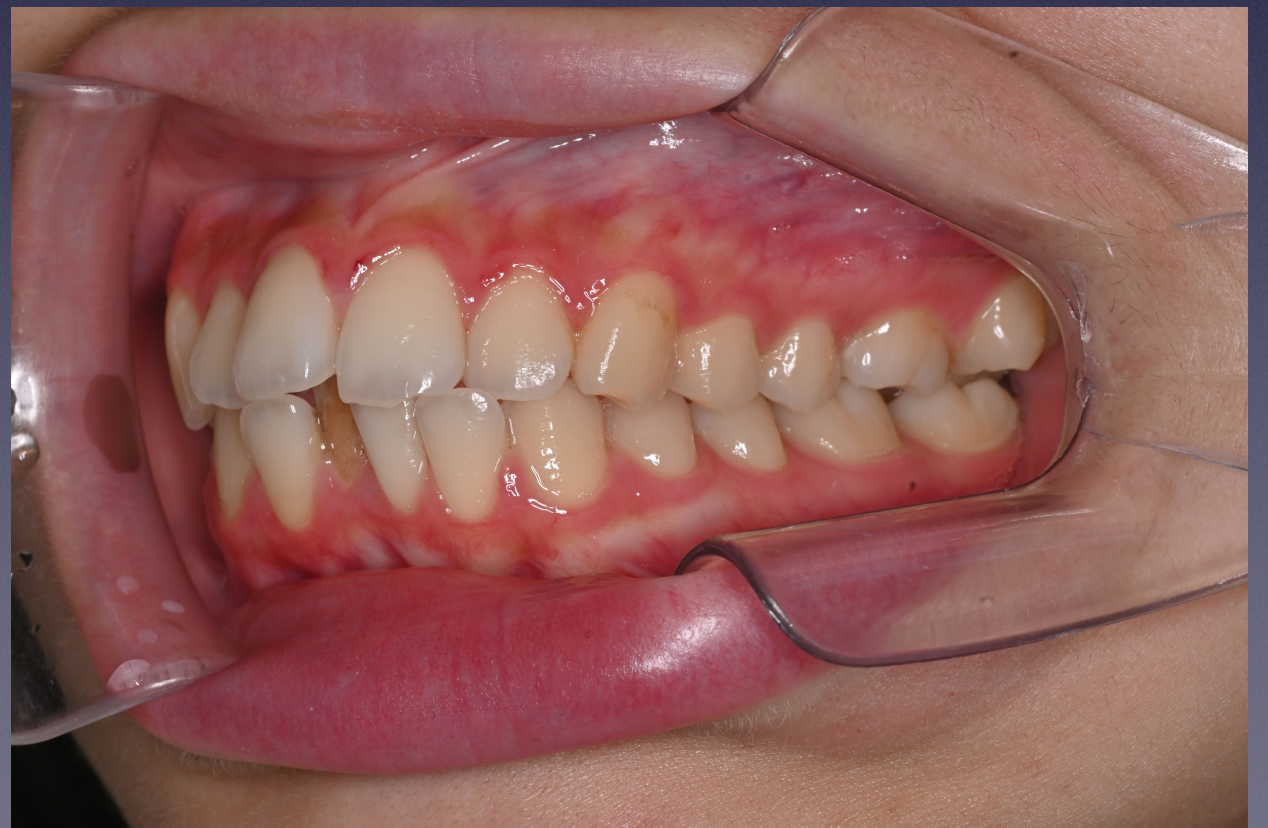

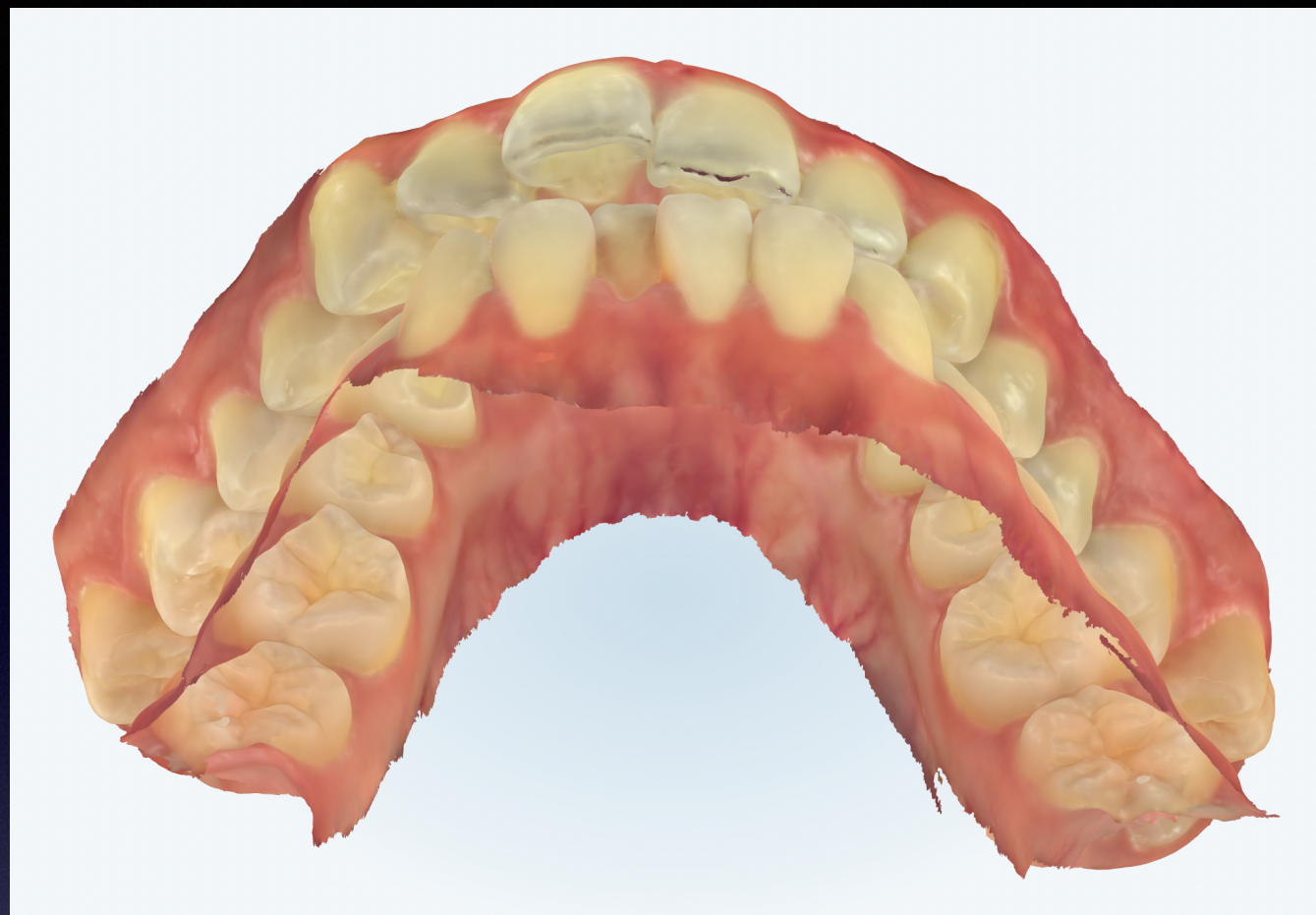

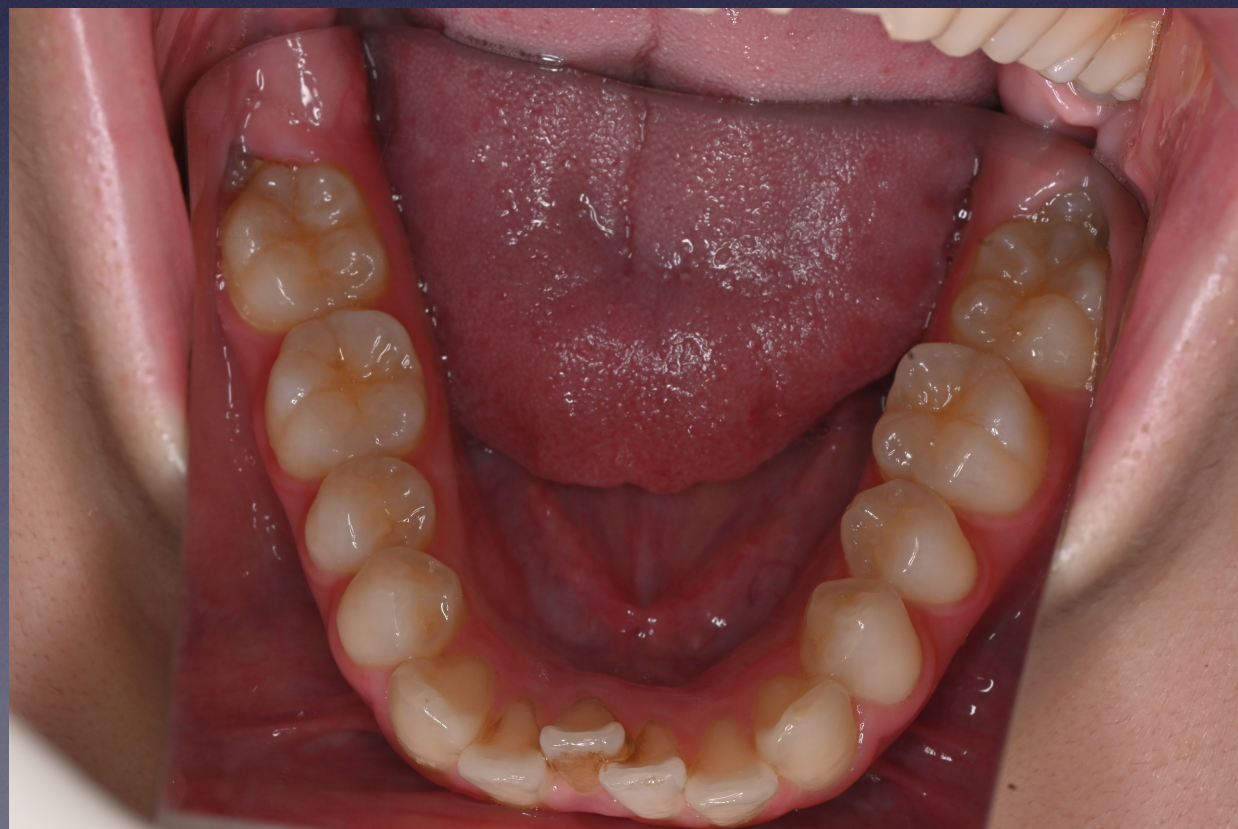

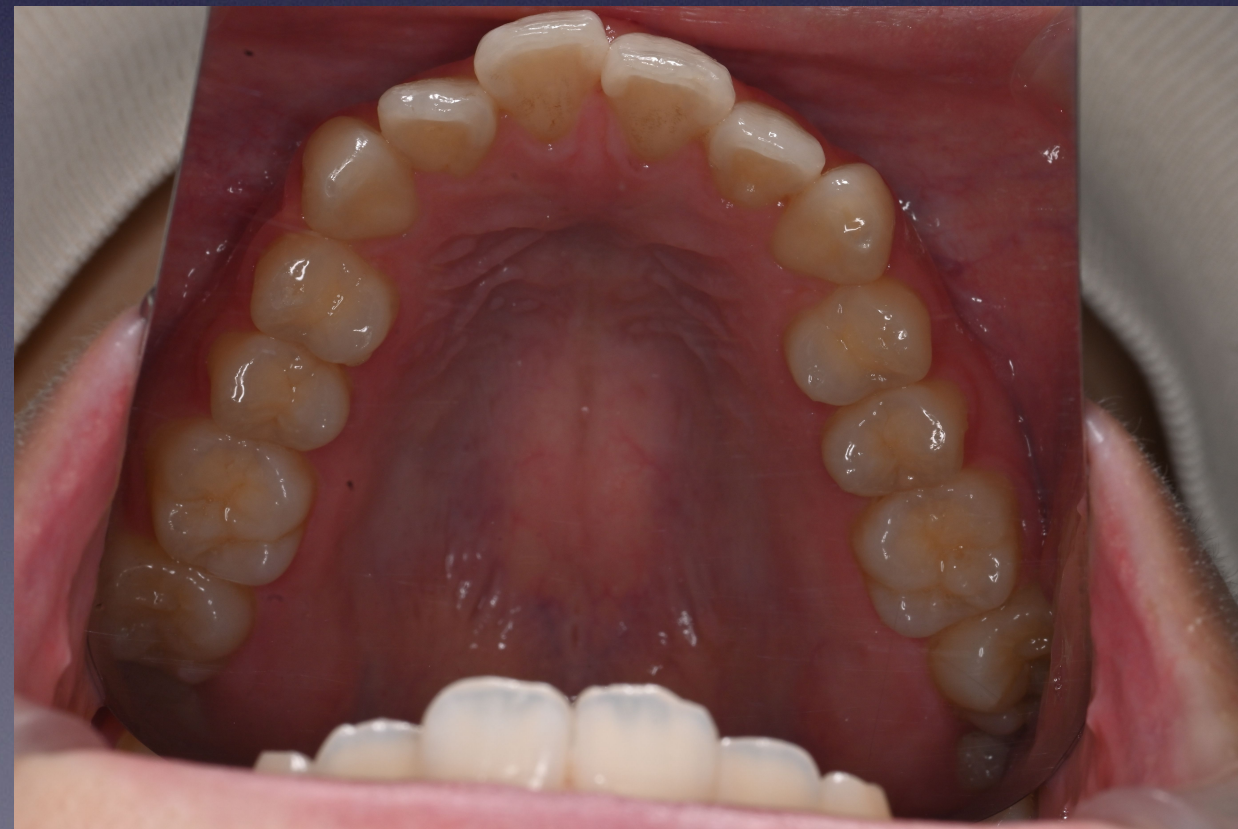

模型評価



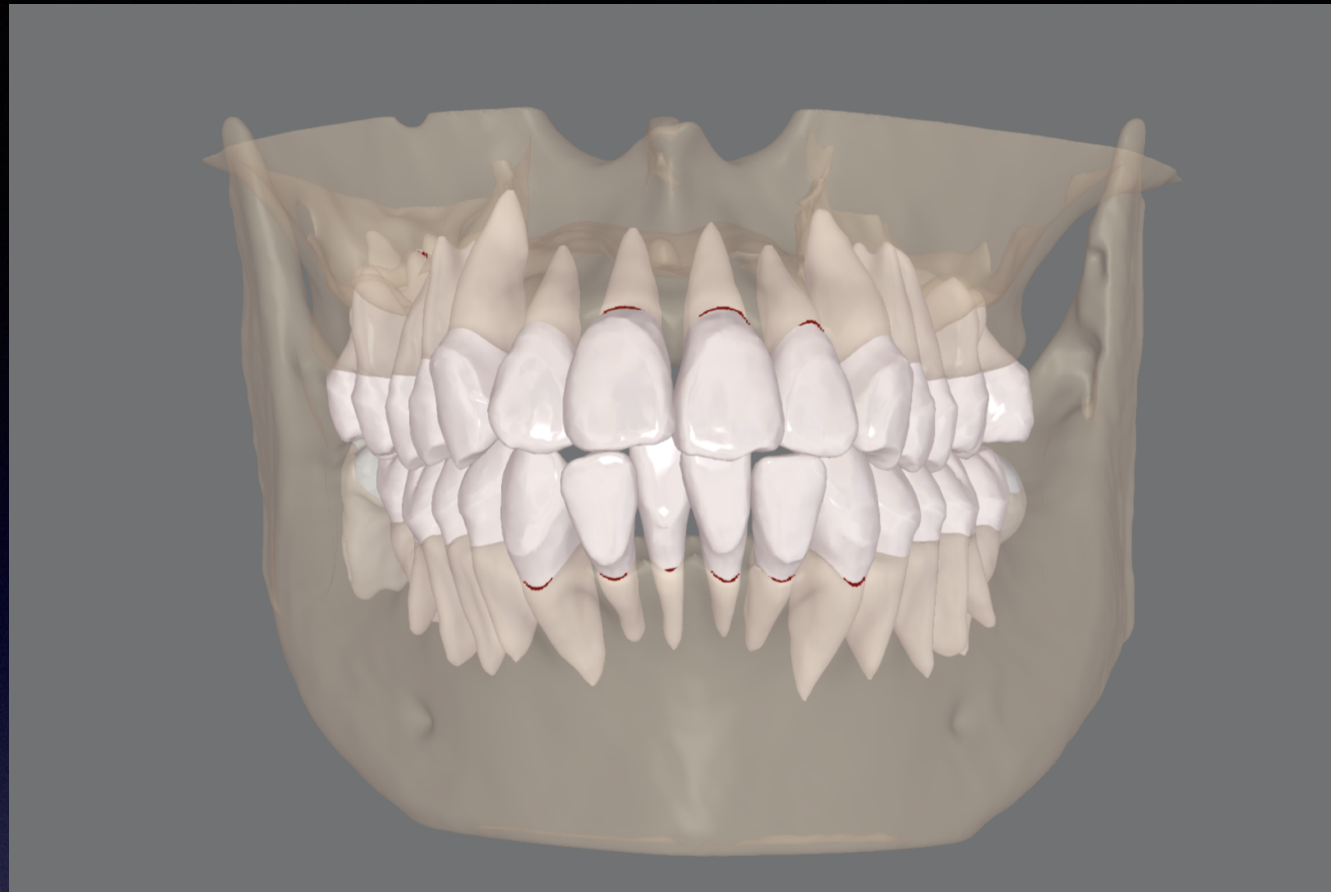

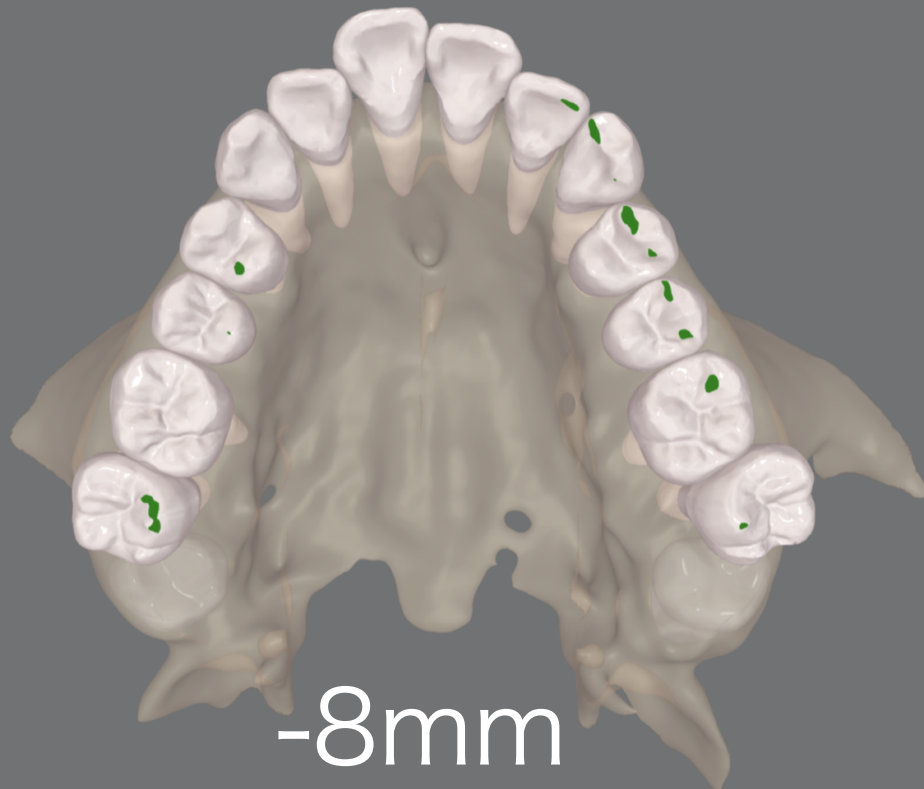

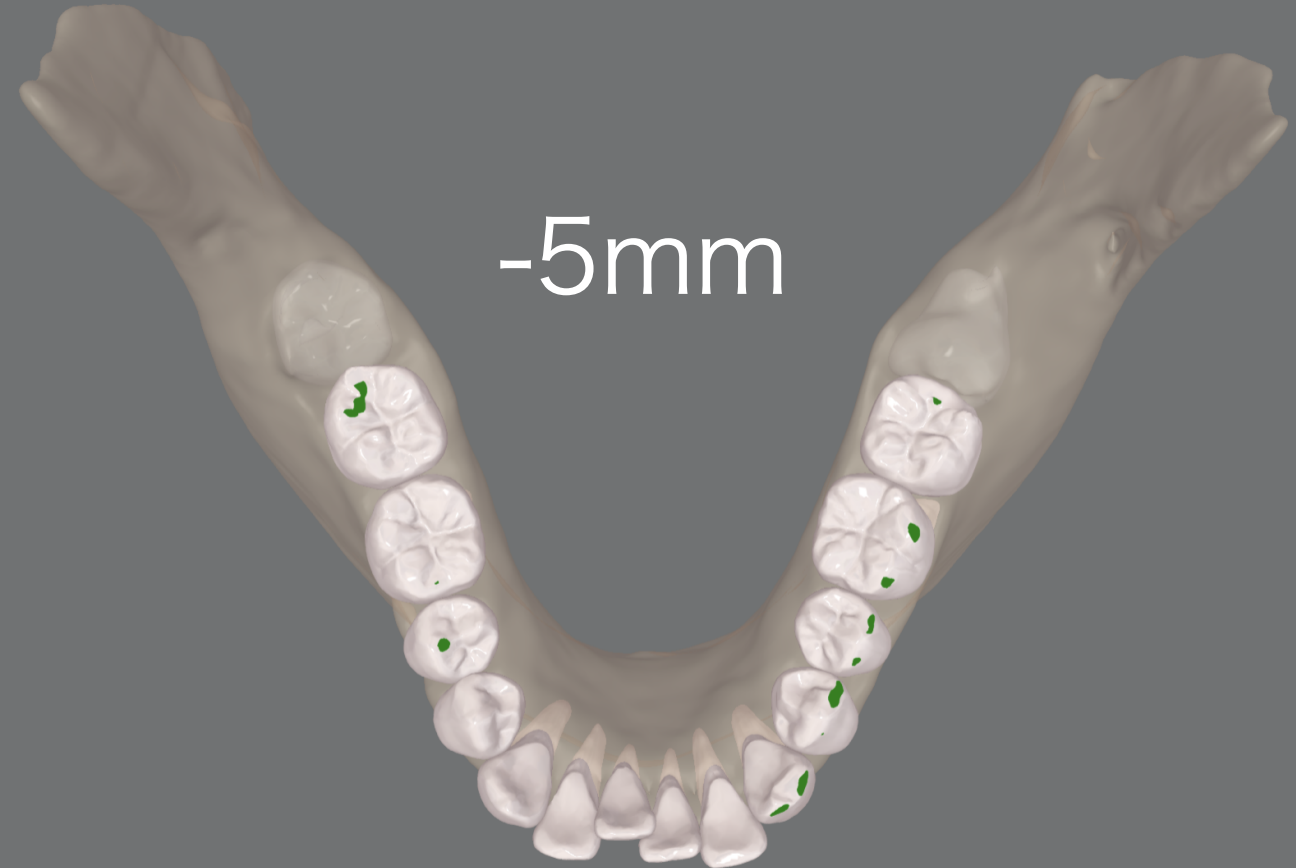

臼齒關係

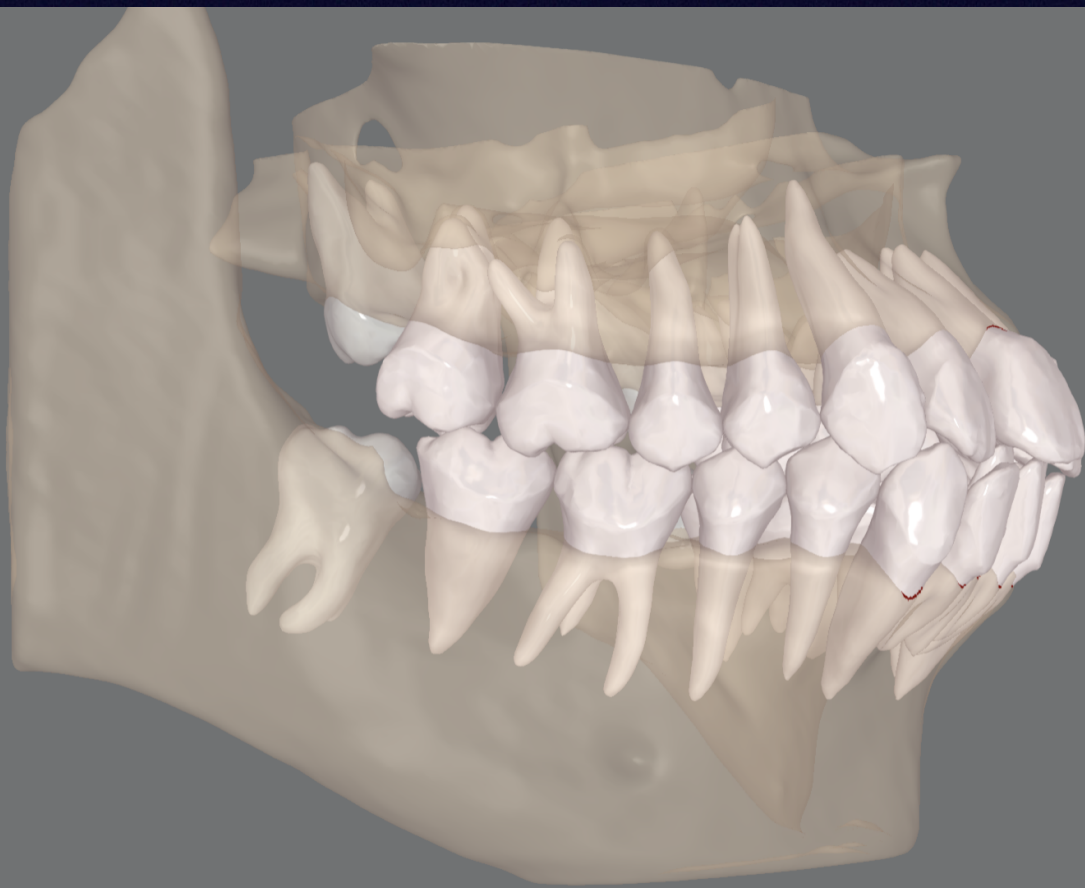

class 3 (3mm)

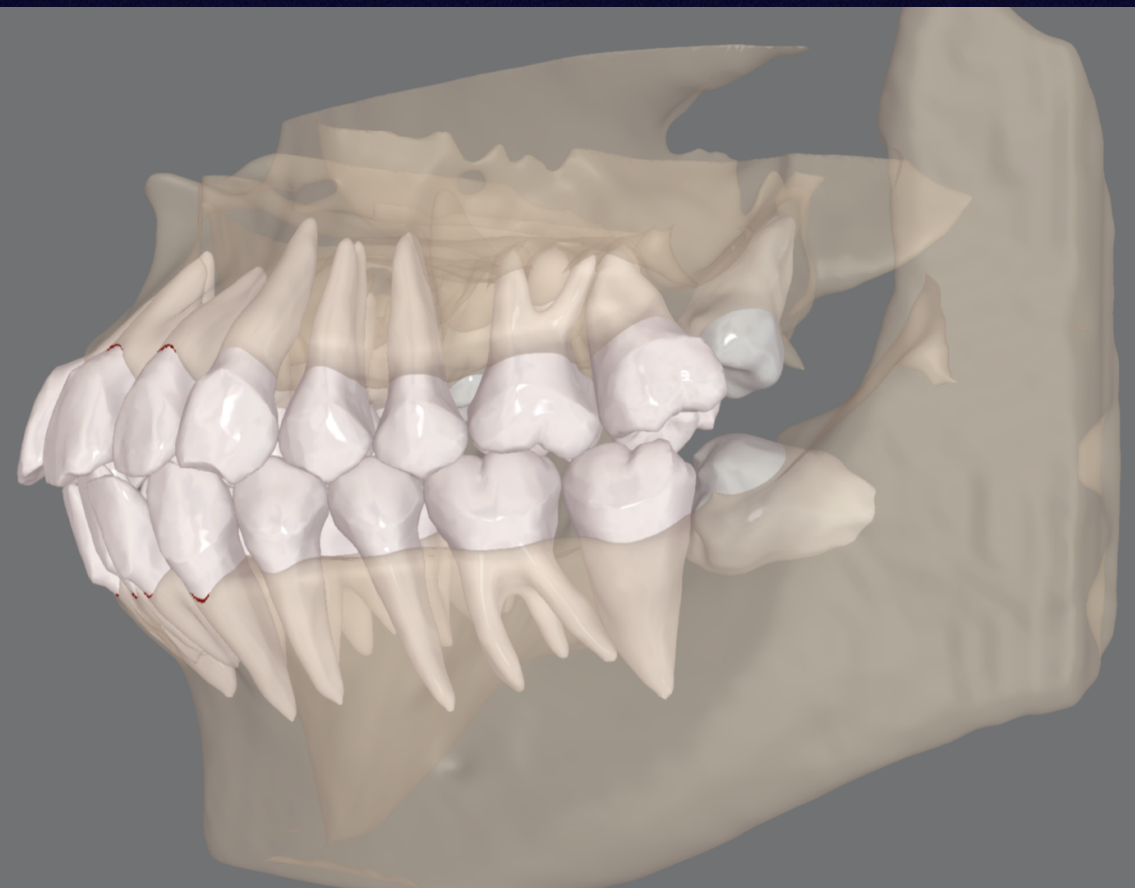

class 3 (2mm)

ALD



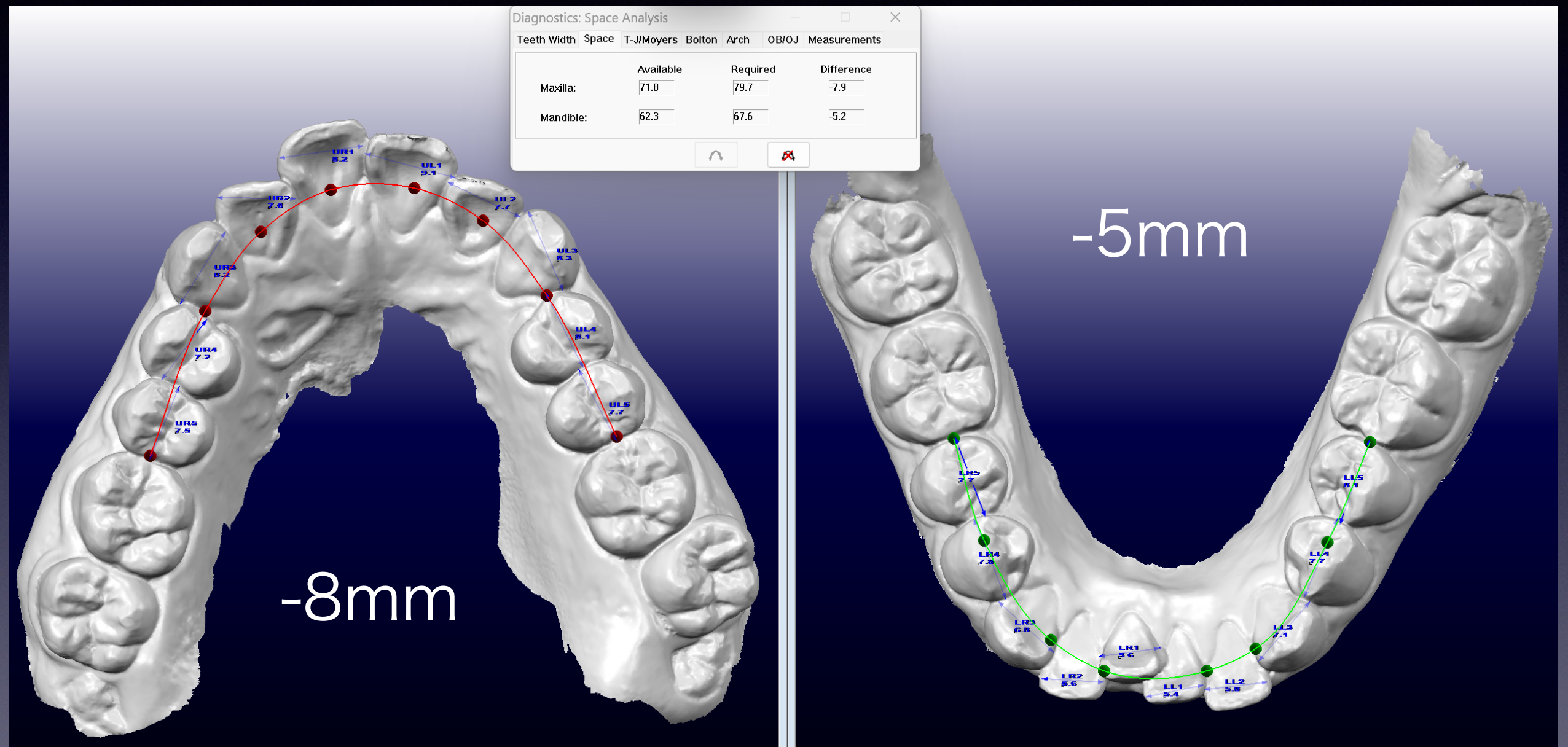

Curve of Spee



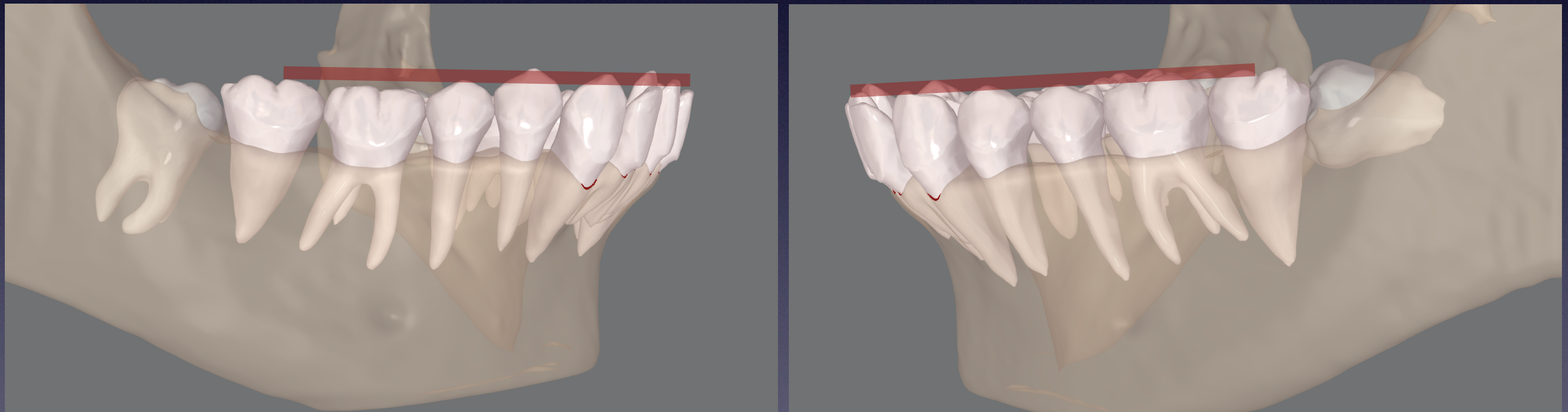

パノラマレントゲン写真

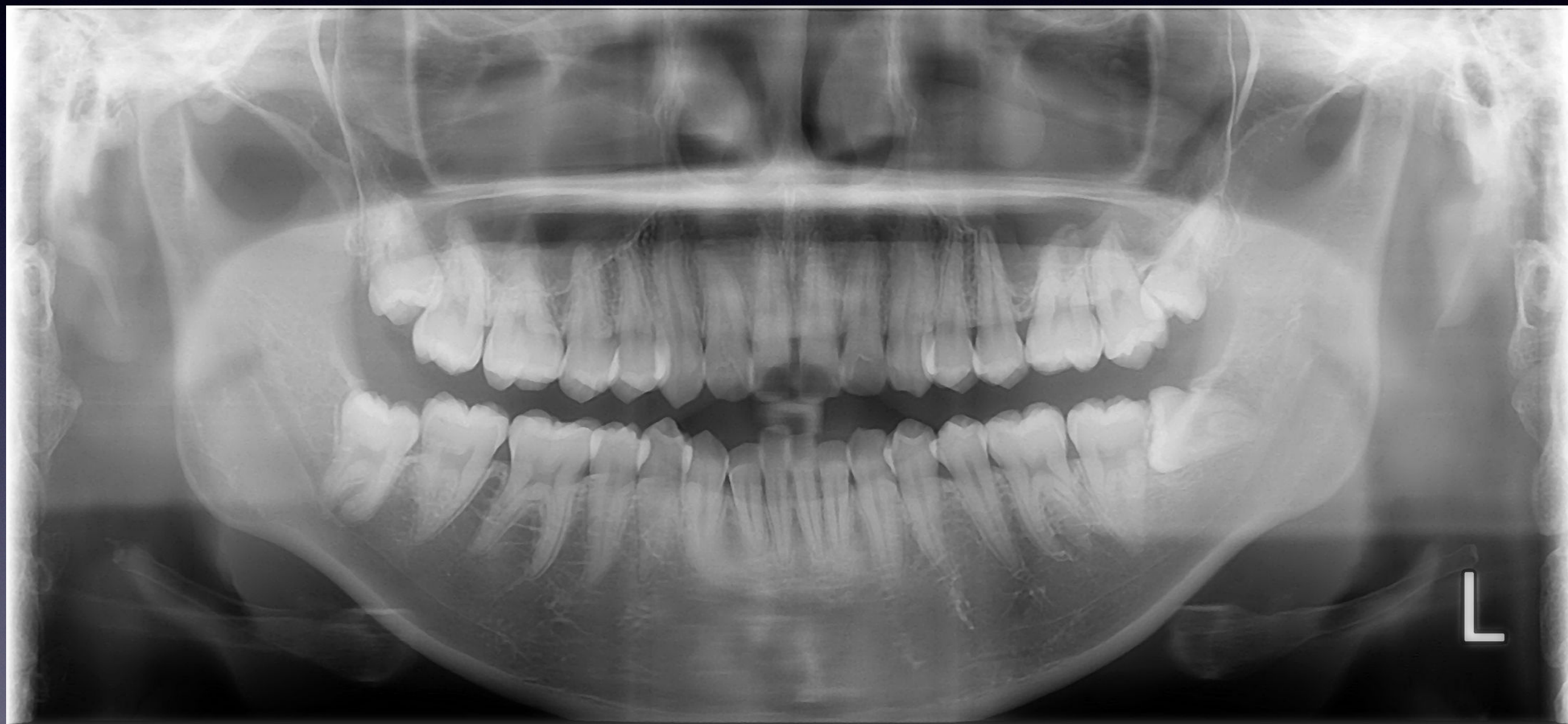

セファロ分析



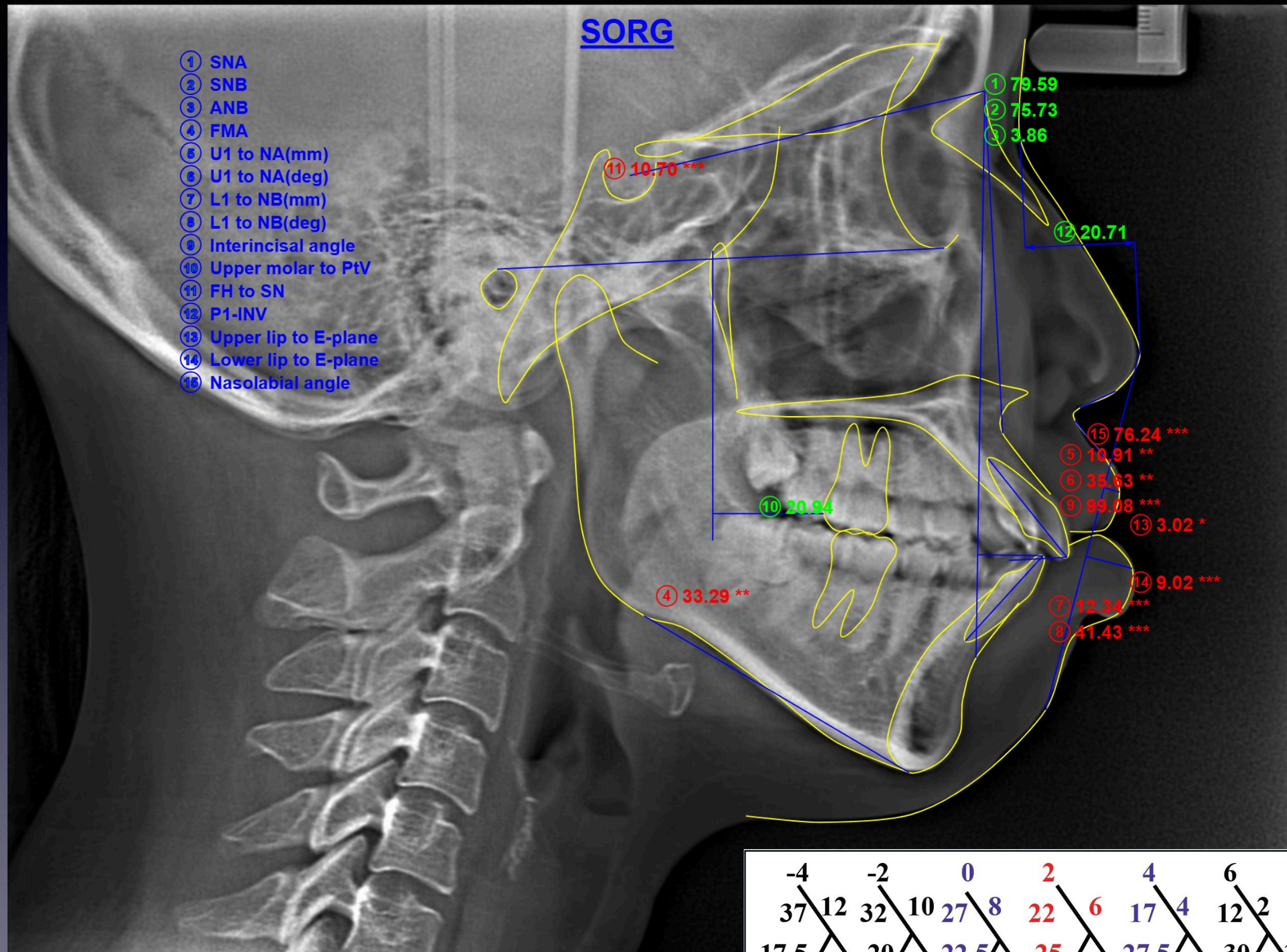

-4	-2	0	2	4	6	8
37	32	27	22	17	12	7
12	10	8	6	4	2	0
17.5	20	22.5	25	27.5	30	32.5
3	4	5	6	7	8	9

セファロ分析



	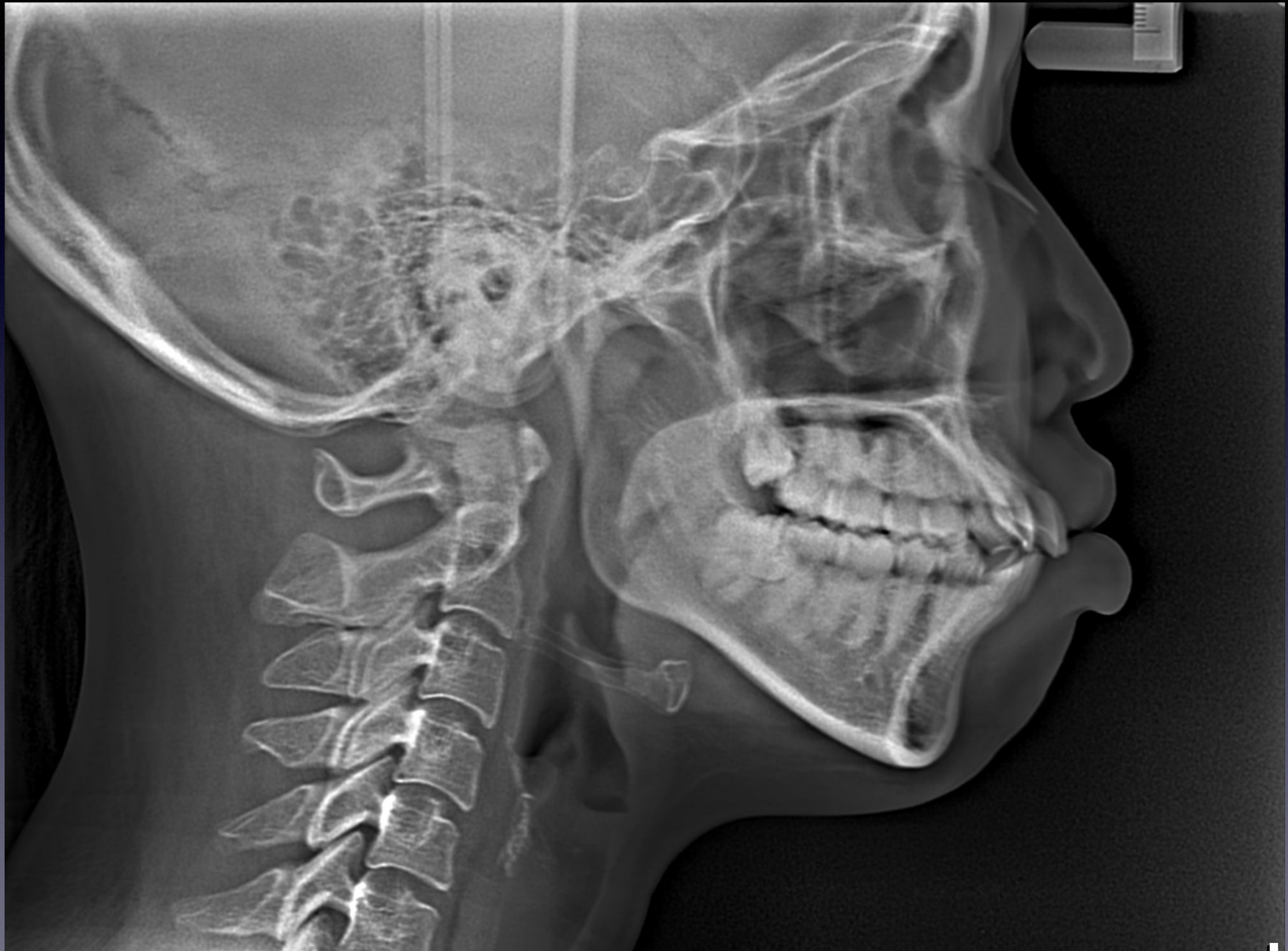 S.O.R.G	Pt名
SNA	82° (FH to SN 補正)	80° (84°)
SNB	80	76° (80°)
ANB	2	4
U1 to NA (mm)	6	11
U1 to NA (angle)	22	36
L1 to NB (mm)	6	12
L1 to NB (angle)	25	41
U1 to L1	131	99
FMA	26	33
FH to SN	7 or 6	11
U6-PTV	age +2	21
OM angle	16	
McNamara line	1±2	

プロフィール





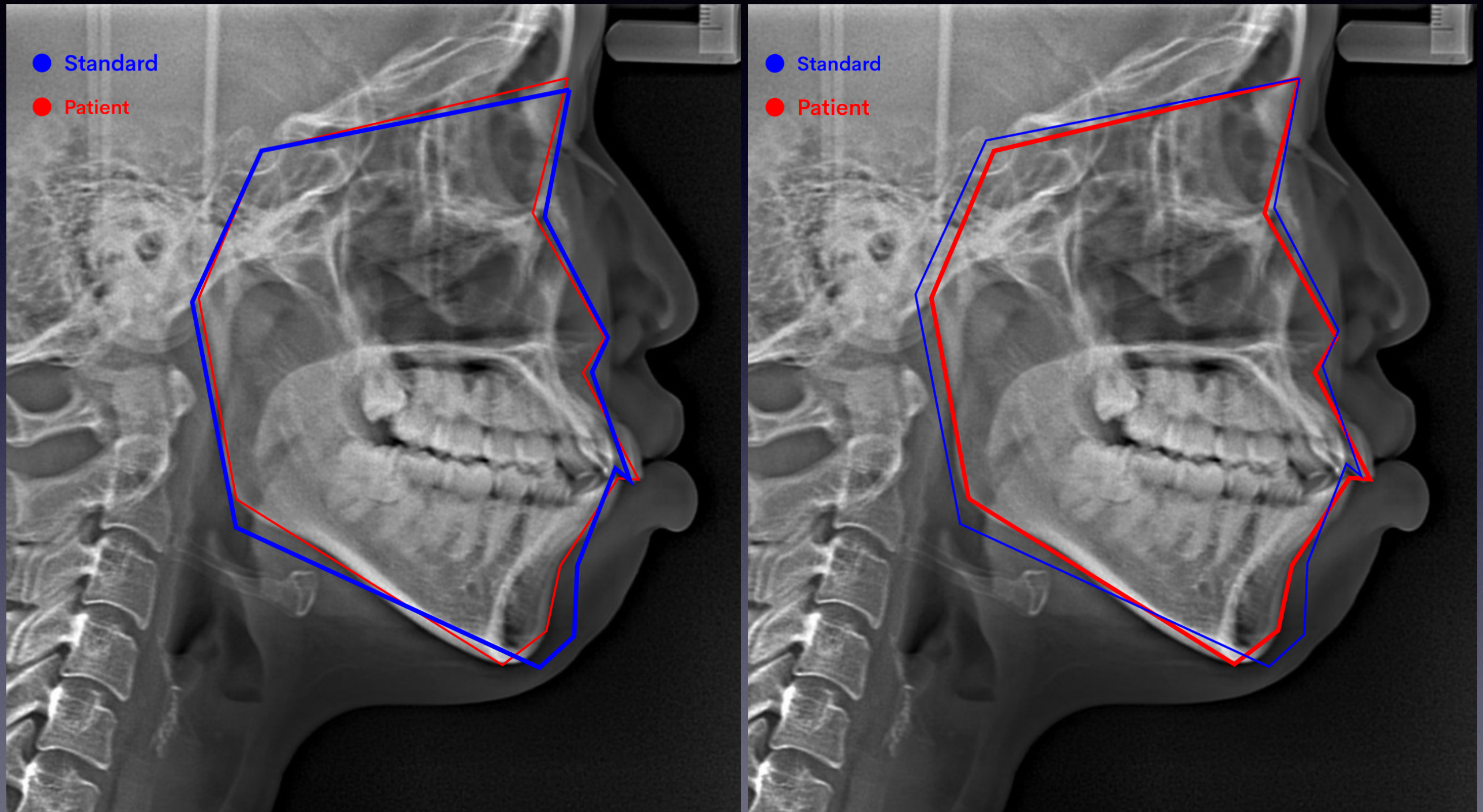

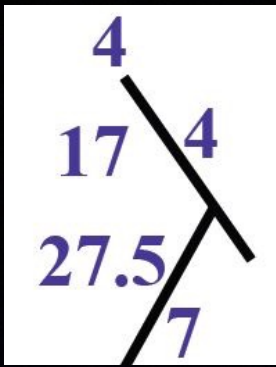

Box Score

	+	—	備考
Crowding		5	
L1 to NB		10	
Curve of Spee		0	
Totals		15	
Ext	15	0	上下左右5-6間TADs
Net		0	

BOLTON ANALYSIS

患者の分析

上顎	8.1	7.9	9.0	9.0	7.8	7.9	
歯番	3	2	1	1	2	3	合計
下顎	7.2	6.2	5.6	5.6	6.1	7.0	

過剰量 上顎0.9 mm